Definite diagnosis of viral haemorrhagic septicaemia infected farmed rainbow trout and histopathologic study of acutely diseased fish in Iran

Rahnama R.^{1*}; Peyghan R.¹; Seyfi Abad Shapouri M.R.²; Rezaie A.²; Shahbazian N.³

Received: August 2017 Accepted: November 2018

Abstract

Viral haemorrhagic septicaemia (VHS) is one of the most important viral diseases in rainbow trout that has caused great losses to the Iranian rainbow trout aquaculture industry in few recent years. In the early autumn of 2015, in order to identify the possible causes of loss, farmed fish were sampled from the epicenter where massive mortalities and economic losses had occurred. Three samples were collected from relevant tissues (i.e. liver, kidney, spleen, heart, and brain) of the rainbow trout with clinical signs of VHS disease. The ethanol, Eagle's minimum essential medium samples were stored in 70% 10% formalin perform RT-PCR, cell-culture (EMEM) and to histopathology examinations, respectively. A virus was isolated using fish cell lines inoculated with a homogenate of the internal organs. Sequencing analysis of truncated N gene confirmed the existence of VHS virus. RT-PCR and histopathology tests indicated the suitability and simplicity of the test as a paraclinical diagnostic method for VHS virus in the region. Haemorrhage, necrosis and other changes in histological sections of the diseased fish demonstrated pathological changes identical with the typical VHS pathology in target organ of the virus (i.e. heart, spleen, liver and kidney). To our knowledge, this is one the first studies that fully focused on the identification of VHSV from farmed trout in Iran by using histopathology examinations.

Keywords: Histopathology, Rainbow trout, RT-PCR, Viral haemorrhagic septicaemia

¹⁻Department of Aquatic Health, Faculty of Veterinary, Shahid Chamran University of Ahvaz, Ahvaz, Iran.

²⁻Department of Pathobiology, Faculty of Veterinary, Shahid Chamran University of Ahvaz, Ahvaz, Iran.

³⁻Aquatic Animal Health and Diseases Management Department, Iranian Veterinary Organization, Tehran, Iran

^{*}Corresponding author's Email: royarahnama60@yahoo.com

Introduction

Viral haemorrhagic septicaemia (VHS) is a severe disease with a wide distribution in marine and species fresh water fish (Einer-Jensen et al., 2004; Dale et al., 2009) that causes high mortality in farmed rainbow (Onchorhynchus mykiss) (Lorenzen et al., 1999: Thiery et al., 2002; Skall et al., 2005). Viral haemorrhagic septicaemia virus (VHSV) belongs the Rhabdoviridae family and Novirhabdovirus genus with negative-stranded **RNA** (Nishizawa al., 2002). VHS virus The consists genome of approximately 12000 nucleotides (nt) and six encoding genes five structural the nucleocapsid protein proteins: (N), the polymerase-associated matrix protein (P), (M), glycoprotein (G), RNA polymerase (L) and non-structural protein (NV) (Benmansour et al., 1997; Einer-Jensen et al., 2004; Duesund et al., 2010).

first isolated VHSV was from rainbow trout in Denmark in 1962 (Lorenzen et al.. 1999: Jensen et al., 2004). During the last VHS viruses have reported in different parts in the Northern hemisphere, ranging from the West and East Europe to the Gulf of Alaska and Japan (Snow et al., 2005; Garver et al., 2013). VHS mainly impacts the rainbow trout farming industry and it can cause up to 90% mortality in affected farms (Benmansour *et al.*, 1997; Moran and Fofana, 2007).

The cause of death is considered to be impairment of osmotic balance. Clinical signs include: edema and red hemorrhagic spots around the eyes and on the gills, and hemorrhages in the viscera and muscles. Based on the clinical and pathological signs VHS infections are classified into three phases: acute, chronic and nervous. The acute phase of the disease is usually accompanied by high losses. Notable mortality occurs in chronically infected fish also, but the process is prolonged. display symptoms such lethargy, dark color, exophthalmia, and anemia. but severe no gross hemorrhage. At late stages of the epidemic, mortality eventually ceases and survivors may become carriers of the disease and shed the virus with urine and sexual fluids (Wolf, 1988; Soliman and El-Matbouli, 2006).

In the diseased fish, degenerative changes and necrosis are found in most parts of the internal organs of the fish. However the microscopic changes are generally confined to the liver, kidneys, spleen, and heart (i.e. focal hepatic necrosis, necrosis hemorrhage in hematopoietic tissue and necrosis of the intestinal submucosa (Yasutake and 1970; Amlacher et Snieszko, al., 1988). Despite 1980; Wolf, intensive research on development of a vaccine or therapeutic methods against VHS for three decades. there are no commercial vaccines and no effective therapies available

for this disease (Byon et al., 2005; Vinay et al., 2013).

Molecular techniques are potentially fast and sensitive tools diagnose fish viral diseases (Altinok and Kurt, 2003; Pierce et al., 2013). In the diagnosis of VHS, according to the full or partial sequencing of the gene N or NV and G, four genotypes have been identified for VHSV. These genotypes show some degree of host and geographic specificity (Nishizawa et al., 2002; Duesund et al., 2010; Pierce et al., 2013).

According to report from FAO (Fisheries FA, 2010), rainbow trout production predominantly occurs in Chile, Iran, Turkey, Norway, US, Denmark and France. The increasing development trout production has been accompanied by an increase in disease problems (Collet, 2014). Such problems were reported in Iranian rainbow farms since early autumn of 2015, which caused significant economic losses to the farmers (Rahnama et al.. 2018). Therefore. rapid identification detection and of pathogens can assist in specific successful implementation programs to prevent the spread of disease and minimize economic losses due to viral diseases such as VHS.

One of provinces that has in the recent years frequently suffered from VHS mortalities in rainbow trout farms is Chaharmahal-Bakhtiari Province (located in the west of Iran). According to the

regional authorities in some farms mortality resulted in more than 80% stock loss. Moribund fish usually showed typical clinical signs VHS, such as uncoordinated behavior. loss swimming of appetite, darkening of skin. exophthalmia, and hemorrhage.

The disease has been identified as VHS by the Iranian Veterinary Organization; however, SO far histopathological and molecular identification of the disease has not been reported in this province. The objectives of the present study were detection of causative agents of the outbreaks in recent years in local rainbow trout farms and investigation of histopathological protocols for identification and study the diseased fish. As amplification of a 1-505 bp region of VHSV N gene detected all genotypes of VHSV (OIE, 2009), we used similar primers for detection of the virus in the present study. Histological enable techniques description tissue pathology and highlight the cascade of temporal cellular changes, hence, in this study we focused on the histological changes of the VHS.

Materials and methods

Sampling

In the early autumn of 2014, diseased or moribund fish (150±30) with VHS behavioral and gross pathological symptoms were collected from the farms which were suspected to have contracted VHS by the Aquatic

Research Section of Chaharmahal-Bakhtiari Provincial Veterinary Organization (Fig. 1).

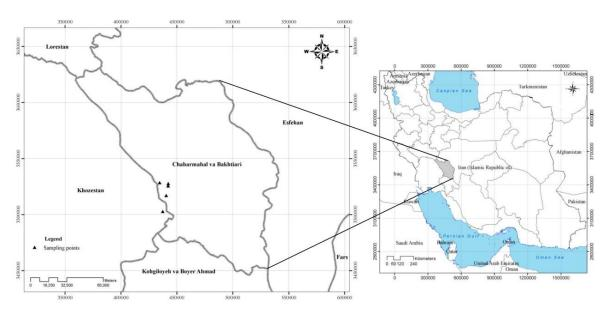

Figure 1: Sampling localities in Chaharmahal-Bakhtiari Province, Iran.

Fish were delivered to the laboratory on ice or frozen, depending on the delivery time. For viral RNA extraction samples were kept on ice during delivery if it took less than 72 h; otherwise, they were frozen quickly and dispatched (Garver *et al.*, 2013).

For histopathologic studies 1 cm³ samples of heart, kidney, spleen and liver were fixed in formalin (10% phosphate-buffered formalin). For cell culture, pooled tissue samples, as named above, were transferred to 9 volumes of minimum essential ingredients EMEM, pH: 7.6, containing 12.5% Tris-Hcl 1%, 10% bovine serum and 100 µg ml⁻¹ gentamicin. All examinations were done on the samples according to Dale *et al.* (2009).

RNA extraction

In order to extract viral RNA, kidney, heart, brain and spleen tissues were taken and frozen in liquid nitrogen. After homogenization, 20-25 mg of the tissue homogenate was collected and stored in RNA later solution (Qiagen[®], Germany) until RNA extraction. RNA was extracted using a commercial kit (RNAx; Qiagen®, Germany) according to the manufacturer's instructions. RNA was eluted in 30 μl diethylpyrocarbonate (DEPC)-treated water and stored at -70 °C until required (Soliman and El-Matbouli, 2006).

Reverse transcription and polymerase chain reaction (RT-PCR)

The primary diagnostic RT-PCR was performed using QIAGEN One-step RT-PCR kit (Qiagen, Germany). The reverse (5'-GCGGTGAAGTGCTGCAGTTCCC-3') and forward (5'-ATGGAAGAAGAA

ATTCGTGAAGCG -3') primers from

were used for RT-PCR (OIE, 2009). The reaction mixture included 5 µl of extracted RNA, 2 µl 10 mM dNTP, 10 μl 5 x RT-PCR reaction buffer and 2 μl enzyme mix. PCR cycles were started with one step of initial denaturation at 94°C for 3 min and amplification was continued with 30 cycles of 94 °C for 30 sec, 55 °C for 30 sec, and 72 °C for 90 sec, and a final extension of 7 min at 72°C. Quality and quantity of the PCR products were analyzed electrophoresis on 1% agarose gel in TAE buffer (Einer-Jensen et al., 2004; OIE, 2009).

Amplified 505-bp fragment PCR product was extracted using GF1 Ambiclean (Gel & PCR) according to manufacturer's instruction (Vivantis®, Malaysia) and was stored at -20 °C.

Cloning and sequencing

Directional cloning of **PCR** product was performed according to the method described in al. (1997).Benmansour **PCR** etproduct and PTZ vector ligated to DH5α lineage of Escherichia coli. This bacterium (E.coli) was agar LB cultured on medium containing ampicillin and the cultured colonies were selected as clones possessing vector and possibly N-VHS gene selection. Some of the cultured colonies were randomly selected and screened by colony **PCR** examination. The recombinant plasmids were extracted using plasmid extraction kit (Vivantis®, Malaysia) and were sequenced (Bioniz[®], Korea).

Cell culture

Virus isolation was performed in the epithelial cell line from Epithelioma (EPC) papulosum cyprini (Lorenzen et al., 1999). Tissue samples from kidney, heart, spleen, and brain were diluted with nine volumes of minimum essential medium (MEM, Sigma, St. Louis, Missouri, USA) containing Earle's salt, L-glutamine, 25 mM Heps, 10% fetal bovine serum (FBS), 100 ng ml⁻¹ of streptomycin sulfate, 100 IU penicillin G, and homogenized using **Biomaster** stomacher at 4°C at a speed of 3000 for 15 min (Elsayed et al., 2006; Rahnama et al., 2018). Homogenates were left to settle at 4 °C for 4h.

A part of the supernatant was filtered using 0.45 μm filters and 150 μl sterile filtered fluid was added to monolayer culture. Flasks were kept at 15 °C and examined for Cytopathic effect (CPE) for 21-28 days (Estepa *et al.*, 1993; Skall *et al.*, 2004; Dadar *et al.*, 2015).

Histological examination

Fixed tissue samples of liver, kidney, spleen, and brain heart. were dehydrated, cleared, embedded paraffin wax and sectioned according to routine procedures of the pathology lab and stained with haematoxylin and eosin (H&E). Then the slides were analyzed by light microscopy (Raja-Halli et al., 2006; Dale et al., 2009; Ahmadi et al., 2011).

Results

Amplification, sequence determination and cloning of the N-VHS gene

Electrophoresis of RT-PCR product in 1% agarose gel compared to a 1 kb size marker (Fermentas[®], Lithuania) showed DNA fragments of about 505 bp (Fig. 2). Following amplification of this segment and cloning, the appearance of colonies on LB agar medium containing ampicillin indicated the success of bacterial transformation by the plasmid.

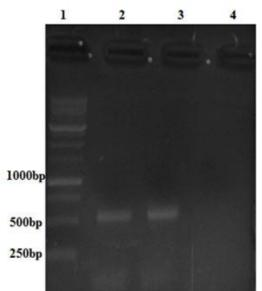

Figure 2: Electrophoresis of PCR product, 1kb DNA (lane 1) RT-PCR product replicates, 505 bp (lanes 2 and 3) and negative control (lane 4).

Virus isolation

The VHSV isolates were separated from homogenized pooled sample of moribund rainbow trout in the first passage on EPC cells. Cytopahtic effects appeared in 5-7 days post

To ensure that the transformed bacteria contain a recombinant plasmid, bacterial colonies were screened by PCR. The results of screening for some colonies are illustrated in Fig. 3.

Sequencing of the insert in three recombinant plasmids followed by evaluation of sequences by BLAST search in NCBI, revealed that the cloned DNA segment was 100% similar to the sequence of VHS N-gene. Sequencing also indicated that the insert was successfully cloned in PTZ.

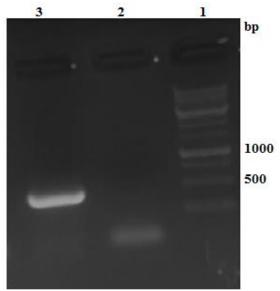

Figure 3: Colony PCR of randomly selected colonies.Lane1, 1kb DNA ladder, lanes 2: negative colonies, lanes 3: colonies possessing recombinant plasmid (505bp).

inoculation. These effects consist of rounding of cells, fusion with adjacent cells to form syncytia, and the appearance of nuclear or cytoplasmic inclusion bodies, resulting in total destruction of monolayer (Fig. 4).

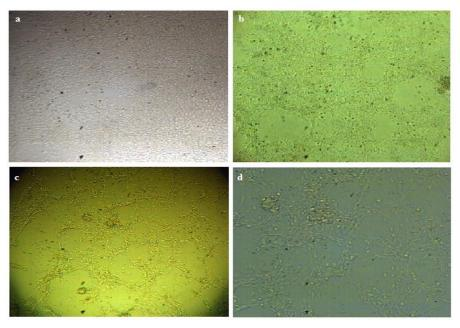

Figure 4: Control cell culture (a) and cytopathic effect caused by VHSV in EPC cell line at day 3 (b), 5 (c) and 7 (d) post-inoculation.

Histopathological examination

Microscopic examination revealed widespread necrotic foci of varying sizes in the liver. Remnants of the dead cells were seen in these areas. Hepatocyte apoptotic bodies common throughout the liver tissue (Fig. 5a and 5b). Also nuclear alteration and chromatin margination were detected (Fig. Engorgements of sinusoids 5b). with erythrocytes were detected in some livers (Fig. 5c).

Microscopic examination of kidney revealed severe necrosis hematopoietic tissue and substituted by erythrocytes, increasing of melanomacrophage centers and scattered black pigments (Fig. 6a, 6b and 6e). There was diffuse tubular degeneration, characterized by tubular cell vacuolation (Fig. 6d). Membranous glomerulonephritis with the accumulation of eosinophilic materials

in the urinary spaces (proteinuria) and extending of the mentioned space were seen (Fig. 6b). Also eosinophilic intracytoplasmic inclusion bodies were detected in tubular cells (Fig. 6c).

Histopathological study of spleen showed diffuse necrosis of hematopoietic tissue and accumulation of erythrocytes (Fig. 7). Heart microscopic examination revealed necrosis of cardiac muscle cells and accumulation of erythrocytes beneath the epicardium (Fig. 8a and 8b).

Histopathological examination of brain revealed meningoencephalitis in the optic lobe and cerebellum. There were prominent thickenings of the pia matter due to infiltration of mononuclear cells (Figs. 9a, 9b and 10). Also ischemic cell changes were observed in the perikaryon of neurons which are characterized by shrinkage and dark blue cell bodies. Gliosis and

increasing of Virchow robin spaces were seen (Fig. 11a and 11b).

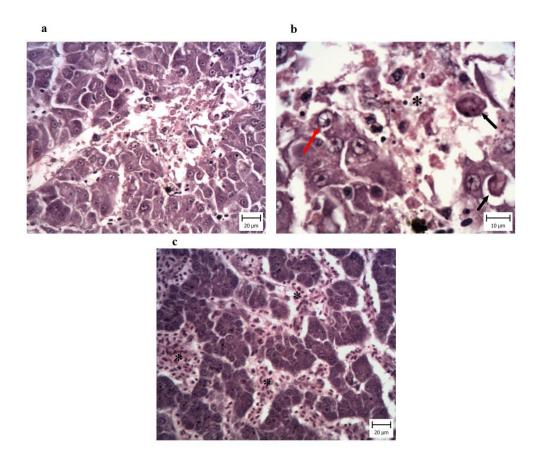

Figure 5: Liver of Rainbow trout (*Onchorhynchus mykiss*). a: One area of hepatocytes necrosis (H&E, Bar: 20μm). b: A part of Figure 4a with higher magnification. In this area remnant of dead hepatocytes (asterisk) and apoptosis of hepatocytes (black arrows) are obvious. Also nuclei of adjacent normal hepatocytes show changes include margination of chromatin (red arrow) (H&E, Bar: 10μm). c: Congestion of sinusoids (asterisk) which is characterized with accumulation of erythrocytes and sinusoids are distended. (H&E, Bar: 20μm).

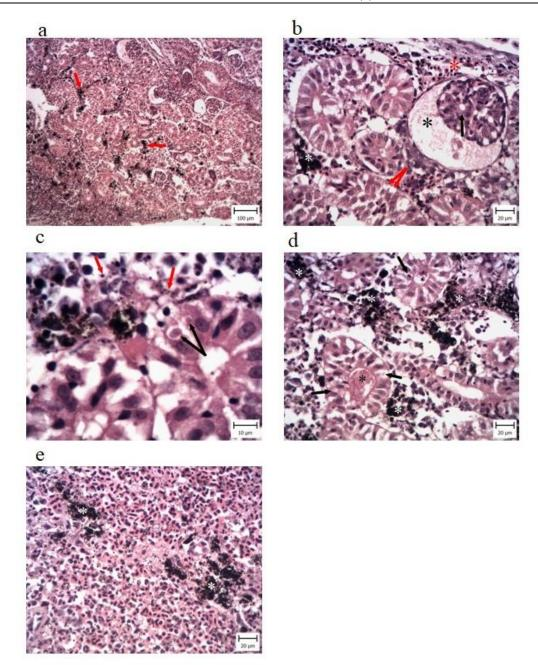

Figure 6: a: Kidney of Rainbow trout (Onchorhynchus mykiss). a: Increase of melanomacrophage aggregates (red arrows) (H&E, Bar: 100μm). b: A part of Figure 6a with higher magnification. The membranous glomerulonephritis (black arrow) and increase of urinary space (black asterisk) which is filled with eosinophilic materials are seen. Aggregation of melanomacrophages between tubules (white asterisk) and vacuolation of tubular cells are obvious (red arrows). Substitution of haematopoietic tissue with erythrocytes is seen (red asterisk) (H&E, Bar: 20μm). c: Black pigments (red arrows) which are scattered in the tissue. Also intracytoplasmic inclusion bodies are indicated (black arrows) (H&E, Bar: 10μm). d: The tubular degeneration (arrows) and existence of eosinophilic materials in the lumen of tubules (black asterisk) are obvious. Aggregation of melanomacrophages between tubules (white asterisk) is also seen (H&E, Bar: 20μm). e: Increased number of erythrocytes which are diffusely seen, and aggregation of melanomacrophages (white asterisk) are observed (H&E, Bar: 20μm).

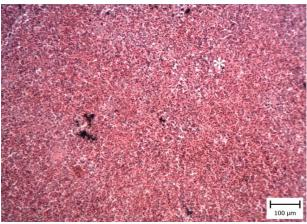

Figure 7: Spleen of Rainbow trout (*Onchorhynchus mykiss*). Increasing erythrocytes which are diffusely seen (white asterisk) (H&E, Bar: 100μm).

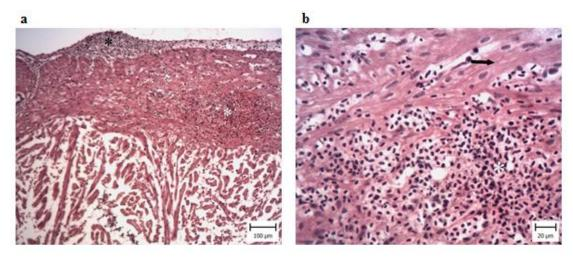

Figure 8: Heart of Rainbow trout (*Onchorhynchus mykiss*). a: Note haemorrhage between heart muscles (white asterisk) and beneath the epicardium (H&E, Bar: 100μm). b: A part of Figure 8a with higher magnification. Note accumulation of erythrocytes (white asterisk) between heart muscles (black arrow) (H&E, Bar: 100μm).

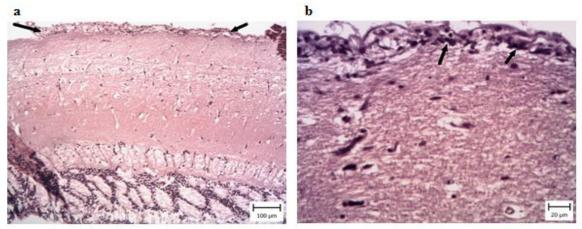

Figure 9 Mid-brain optic lobe of Rainbow trout (Onchorhynchus mykiss). a: Note prominent thickening of meninges (arrows) (H&E, Bar: 100μm). b: Optic lobe of Rainbow trout (Onchorhynchus mykiss). Note infiltration of mononuclear cells in the pia matter (arrows) (H&E, Bar: 20μm).

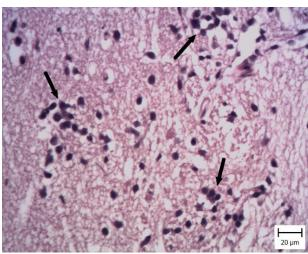

Figure 10: Mid brain of Rainbow trout (Onchorhynchus mykiss). Note gliosis which is characterized by accumulation of microglia (dark arrows) (H&E, Bar: 20µm).

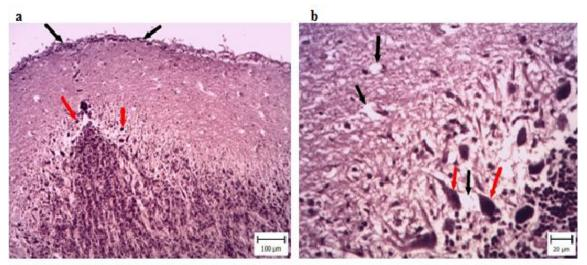

Figure 11: Cerebellum of Rainbow trout (Onchorhynchus mykiss). a: Thickening of pia matter (black arrows) and ischemic cell changes (red arrows) are obvious (H&E, Bar: 100µm). b: A part of picture 11a with higher magnification. Note ischemic cell changes of purkinje cells which have shrunk and dark (red arrows). Free spaces around them and vessels indicated increasing of Virchow robin space (dark arrows) (H&E, Bar: 20µm).

Discussion

Viral infections lead to economical in the and significant losses aquaculture industry and cause serious outbreaks. Therefore rapid identification of causative agents of fish diseases to control disease transmission is necessary. VHS is known as one of the most important fish disease which mainly affects the rainbow trout (O.mykiss) farming industry and may represent emerging risk for other fish an species. **Problems** related to identification isolation and of viruses has led to the development of rapid and reliable tests including various RT-PCR. cell culture. immunohistochemistry and histopathology methods. For these

sensitive and specific purposes techniques for detection of VHSV, such as PCR and cell culture are necessary and also some other simple techniques like histopathology are useful to ensure the causative agent of disease.

Macroscopic pathology, histopathology, molecular biology, and virus isolation findings in this study fully confirm VHSV outbreak rainbow trout farms Chaharmahal-Bakhtiari province in Western Iran, for the first time. The outbreak occurred in the intensive rainbow trout farming areas with detrimental impacts on the industry. The mortality in the affected farms was variable and different signs of disease were seen that had been related several forms the location disease and the the farms.

The clinical pathological and results of this study are consistent previously described features of VHS reported in rainbow trout (Yasutake Rasmussen 1967: and Brudeseth et al., 2002: Kim and Faisal 2010a: Kim and Faisal. 2010b: Kim and Faisal 2011: Al-2011). Hussinee et al.. Yasutake and Rasmussen (1967) carried out the first histopathology of the VHS in rainbow trout in an experimental infection. Their results indicate the kidneys as the primary target organ, followed by spleen, liver, pancreas, and adrenal cortex. Viral damage in hematopoietic tissue the (anterior kidney) is more severe than in the posterior region (Skall et al., 2005).

with the In agreement other investigators (Raja-Halli et al..2006; Dale et al., 2009), in the present study microscopic examination of kidney samples revealed necrosis of severe hematopoietic tissue and tissue replacement by erythrocytes (hemorrhage). Also, increased melanomacrophages centers and scattered black pigments were prominent findings that have also been reported by Raja-Halli et al. (2006)and Dale etal. (2009).Diffuse tubular degeneration was with characterized tubular cell vacuolation. Membranous glomerulonephritis with accumulation of eosinophilic materials the urinary spaces (proteinuria) and extension of the space glomerular were also compatible with the findings Kim and Faisal (2010a) and Kim and Faisal (2011).Eosinophilic intracytoplasmic inclusion bodies detected in the tubular cells were typical of the virus (Wolf, 1988). Viremia on day 1-4 post-infection endothelial cells exposes the virus and related injury (Brudeseth et al., 2002; Smail and Snow, 2011) and our findings on the early cases of the disease were indicative of extensive endothelial damage.

Hepatic sinusoid engorgement with blood, and focal to extensive necrobiotic changes, cytoplasmic vacuolation. pyknosis and karyolysis were further signs of damage viral to the liver. Interestingly, despite this clear

effect hepatic on morphology, al.Evensen (1994)and etBrudeseth et al. (2002) have shown that liver endothelial cells are not directly affected by VHSV and. may thus. lack the appropriate attachment. Kim receptor for viral and Faisal (2010a)compared susceptibility of some Great Lake fish species to North American viral haemorrhagic septicaemia virus. Their results showed salmonids displayed significantly less pathological changes compared to other species. Rainbow trout liver tissues demonstrated multifocal of necrosis and areas with vacuolation degeneration, hepatocyte containing pyknotic nuclei which was similarity noted in brook trout. Our findings are contrary to these reports, and trout hepatic displayed severe injuries that could be associated with viral pathogenicity and tropism. Also, mentioned researchers the above reported that largemouth bass was the only species to show congestion of the kidney. Typical histological focal multifocal changes are to degeneration and necrosis variety of tissues, although the pattern varies between species and virus genotypes (Isshiki et al., al., 2001: Brudeseth et 2005: 2007), and there Lumsden et al., be vasculitis (Wolf, can also 1988; Lumsden al., 2007). et Furthermore. changes associated with environmental and management further factors. can

complicate histopathological features of the disease.

Using cell culture-assisted virus isolation, molecular detection and histopathology, our study identified and confirmed the existence VHS disease in the region for the first time. Further studies are necessary to evaluate the isolated VHS virus in the region and to study pathogenesis of the virus in experimentally infected rainbow trout.

Acknowledgments

The authors are grateful to Veterinary Faculty of Shahid Chamran University of Ahvaz for funding this work. Also, we would like to thank the Iranian Veterinary Organization and Central Veterinary Laboratory in particular for their assistance in this project.

References

Ahmadi, M., Akhlaghi, M., Oryan, A. and Hosseini, A., 2011. Infectious pancreatic necrosis in a recirculating rainbow trout (*Oncorhynchus mykiss*) culture system. *Turkish Journal of Veterinary and Animal Sciences*, 35(5), 303-309.

Al-Hussinee, L., Lord, S., Stevenson, R.W., Casey, R.N., Groocock, G.H., Britt, K.L. and Lumsden, J.S., 2011. Immunohistochemistry and pathology of multiple Great Lakes fish from mortality events associated with viral haemorrhagic septicaemia virus type IVb. *Diseases of Aquatic Organisms*, 93(2), 117-127.

- Altinok, İ. and Kurt, İ., 2003. Molecular diagnosis of fish diseases: a review. *Turkish Journal of Fisheries and Aquatic Sciences*, 3(2).
- Amlacher, E., Ude, J., Rudolph, C. and Ernst, G., 1980. Direct electron microscopical visualization of the presumptive virus of viral haemorrhagic septicaemia (VHS) in the rainbow trout Salmo gairdneri Richardson and additional histopathological and haematological observations. **Journal** of Fish Diseases, 3(1), 55-62.
- Benmansour, A., Basurco, B., Monnier, A.F., Vende, P., Winton, J.R. and de Kinkelin, P., 1997. Sequence variation of the glycoprotein gene identifies three distinct lineages within field isolates of viral haemorrhagic septicaemia virus, a fish rhabdovirus. Journal of General Virology, 78(11), 2837-2846.
- **Brudeseth, B.E., Castric, J. and Evensen, Ø., 2002.** Studies on pathogenesis following single and double infection with viral hemorrhagic septicemia virus and infectious hematopoietic necrosis virus in rainbow trout (*Oncorhynchus mykiss*). Veterinary Pathology Online, 39(2), 180-189.
- Brudeseth, B.E., Raynard, R.S., King, J.A. and Evensen, Ø., 2005. Sequential pathology after experimental infection with marine viral hemorrhagic septicemia virus isolates of low and high virulence in turbot (*Scophthalmus maximus* L.). *Veterinary Pathology Online*, 42(1), 9-18.

- Byon, J.Y., Ohira, T., Hirono, I. and Aoki, T., 2005. Use of a cDNA microarray to study immunity against viral hemorrhagic septicemia (VHS) in Japanese flounder (*Paralichthys olivaceus*) following DNA vaccination. *Fish and Shellfish Immunology*, 18(2), 135-147.
- Collet, B., 2014. Innate immune responses of salmonid fish to viral infections. *Developmental and Comparative Immunology*, 43(2), 160-173.
- Dadar, M., Memari, H.R., Vakharia,
 V.N., Peyghan, R., Shapouri, M.S.
 A., Mohammadian, T. and
 Ghasemi, M., 2015. Protective and immunogenic effects of *Escherichia coli*-expressed infectious pancreatic necrosis virus (IPNV) VP2-VP3 fusion protein in rainbow trout. *Fish and Shellfish Immunology*, 47(1), 390-396.
- Dale, O.B., Ørpetveit, I., Lyngstad, T.M., Kahns, S., Skall, H.F., Olesen, N.J. and Dannevig, B.H., 2009. Outbreak of viral haemorrhagic septicaemia (VHS) in seawater-farmed rainbow trout in Norway caused by VHS virus Genotype III. Diseases of Aquatic Organisms, 85(2), 93-103.
- Duesund, H., Nylund, S., Watanabe, K., Ottem, K.F. and Nylund, A., 2010. Characterization of a VHS virus genotype III isolated from rainbow trout (*Oncorhychus mykiss*) at a marine site on the west coast of Norway. *Virology Journal*, 7(1), 1.
- Einer-Jensen, K., Ahrens, P., Forsberg, R. and Lorenzen, N., 2004. Evolution of the fish

- rhabdovirus viral haemorrhagic septicaemia virus. *Journal of General Virology*, 85(**5**), 1167-1179.
- Elsayed, E., Faisal, M., Thomas, M., Whelan, G., Batts, W. and Winton, J., 2006. **Isolation** of viral haemorrhagic septicaemia virus from muskellunge, Esox masquinongy (Mitchill), in Lake St Clair, USA reveals a new Michigan, sublineage of the North American genotype. Journal of Fish Diseases, 29(**10**), 611-619.
- Estepa, A., Frías, D. and Coll, J.M., 1993. In vitro susceptibility of rainbow trout fin cells to viral haemorrhagic septicaemia virus. *Diseases of Aquatic Organisms*, 15, 35-35.
- Evensen, Ø., Meier, W., Wahli, T., Olesen, N.J., Vestergård Jørgensen, P.E. and Håstein, T., 1994. Comparison immunohistochemistry virus cultivation for detection of viral haemorrhagic septicaemia virus in experimentally infected rainbow **Oncorhynchus** trout mykiss. Diseases of Aquatic Organisms, 20(2), 101-109.
- Fisheries FA. Aquaculture
 Department. 2013. Global
 aquaculture production statistics for
 the year. 2010. 52 P.
- Garver, K.A., Traxler, G.S., Hawley, L.M., Richard, J., Ross, J.P. and Lovy, J., 2013. Molecular epidemiology of viral haemorrhagic septicaemia virus (VHSV) in British Columbia, Canada, reveals transmission from wild to farmed

- fish. *Diseases of Aquatic Organisms*, 104(**2**), 93-104.
- Isshiki, T., Nishizawa, T., Kobayashi, T., Nagano, T. and Miyazaki, T., 2001. An outbreak of VHSV (viral haemorrhagic septicaemia virus) infection in farmed Japanese flounder Paralichthys olivaceus in Japan. Diseases Aquatic of Organisms, 47(2), 87-99.
- Kim, R. and Faisal, M., 2010a.

 Comparative susceptibility of representative Great Lakes fish species to the North American virul hemorrhagic septicemia virus Sublineage IVb. Diseases of Aquatic Organisms, 91(1), 23-34.
- Kim, R. and Faisal, M., 2010b.
 Comparative susceptibility of representative Great Lakes fish species to the North American viral haemorrhagic septicaemia virus Sublineage IVb. *Diseases of Aquatic Organisms*, 91(1), 23-34.
- Kim, R. and Faisal, M., 2011.

 Emergence and resurgence of the viral haemorrhagic septicaemia virus (Novirhabdovirus, Rhabdoviridae, Mononegavirales). Journal of Advanced Research, 2(1), 9-23.
- Lorenzen, E., Carstenen, B. and Olesen, N.J., 1999. Inter-laboratory comparison of cell lines for susceptibility to three viruses: VHSV, IHNV and IPNV. *Diseases of Aquatic Organisms*, 37(2), 81-88.
- Lumsden, J.S., Morrison, B., Yason,
 C., Russell, S., Young, K.,
 Yazdanpanah, A. and Way, K.,
 2007. Mortality event in freshwater drum *Aplodinotus grunniens* from Lake Ontario, Canada, associated

- with viral haemorrhagic septicemia virus, Type IV. *Diseases of Aquatic Organisms*, 76(2), 99.
- Moran, D. and Fofana, A., 2007. An economic evaluation of the control of three notifiable fish diseases in the United Kingdom. *Preventive Veterinary Medicine*, 80(2), 193-208.
- Nishizawa, T., Iida, H., Takano, R., Isshiki, T., Nakajima, K. and Muroga, K., 2002. Genetic relatedness among Japanese, American and European isolates of viral hemorrhagic septicemia virus (VHSV) based on partial G and P genes. Diseases of Aquatic Organisms, 48(2), 143-148.
- OIE. Manual of diagnostic tests for aquatic animals. 2009. Chapter 2.3.9; viral haemorrhagic septicaemia. World Organization for Animal Health. pp. 279-298.
- Pierce, L.R., Willey, J.C., Palsule, V.V., Yeo, J., Shepherd, B.S., Crawford, E.L. and Stepien, C.A., 2013. Accurate detection and quantification of the fish viral hemorrhagic septicemia virus with (VHSV) a two-color fluorometric real-time PCR assay. *PloS one*, 8(8), e71851.
- Rahnama, R., Seyfi Abad Shapouri, M.R., Peyghan, R., Rezaie, A. and Shahbazian, N., 2018. Cloning and expression of the constant region of rainbow trout (*Onchorhynchus mykiss*) μ immunoglobulin chain in *Escherichia coli. Iranian Journal of Fisheries Sciences*, 17(3), 573-584.
- Raja-Halli, M., Vehmas, T.K., Rimaila-Pärnänen, E., Sainmaa,

- S., Skall, H.F., Olesen, N.J. and Tapiovaara, H., 2006. Viral haemorrhagic septicaemia (VHS) outbreaks in Finnish rainbow trout farms. *Diseases of Aquatic Organisms*, 72(3), 201-211.
- Skall, H.F., Slierendrecht, W.J., King, J.A. and Olesen, N.J., 2004. Experimental infection of rainbow trout *Oncorhynchus mykiss* with viral haemorrhagic septicaemia virus isolates from European marine and farmed fishes. *Diseases of Aquatic Organisms*, 58(2-3), 99-110.
- Skall, H.F., Olesen, N.J. and Mellergaard, S., 2005. Viral haemorrhagic septicaemia virus in marine fish and its implications for fish farming—a review. *Journal of Fish Diseases*, 28(9), 509-529.
- Smail, D.A. and Snow, M., 2011. 3 Viral haemorrhagic septicaemia. Fish Diseases and Disorders, 3, 110.
- Snow, M., King, J.A., Garden, A., Shanks, A.M. and Raynard, R.S., 2005. Comparative susceptibility of turbot *Scophthalmus maximus* to different genotypes of viral haemorrhagic septicaemia virus. *Diseases of Aquatic Organisms*, 67(1-2), 31-38.
- **Soliman, H. and El-Matbouli, M., 2006.** Reverse transcription loop-mediated isothermal amplification (RT-LAMP) for rapid detection of viral hemorrhagic septicaemia virus (VHS). *Veterinary Microbiology*, 114(3), 205-213.
- Thiery, R., De Boisseson, C., Jeffroy, J., Castric, J., De Kinkelin, P. and Benmansour, A., 2002.

 Phylogenetic analysis of viral

haemorrhagic septicaemia virus (VHSV) isolates from France (1971-1999). *Diseases of Aquatic Organisms*, 52(1), 29-37.

- Vinay, T.N., Kim, Y.J., Jung, M.H., Kim, W.S., Kim, D.H. and Jung, Inactivated vaccine S.J., 2013. against viral hemorrhagic septicemia (VHS) emulsified with squalene and hydroxide aluminum adjuvant provides long term protection in flounder olive (Paralichthys olivaceus). Vaccine, 31(41), 4603-4610.
- Wolf, K., 1988. Fish viruses and fish viral disease. Cornell University Press, Ithaca, NY. 476 P.
- Yasutake, W.T. and Snieszko, S., 1970. Comparative histopathology of epizootic salmonid virus diseases. In Symposium on diseases of fishes. pp. 341-350.
- Yasutake, W.T. and Rasmussen, C.J., 1967. Histopathogenesis of experimentally induced viral hemorrhagic septicemia in fingerling rainbow trout (*Salmo gairdneri*). Bulletin-Office International des Epizooties, 69(7), 977-984.